**Th -GIRAUDMAILLET J-GIRON P -FAJADET**

F, 65 ans

Accident vasculaire cérébral

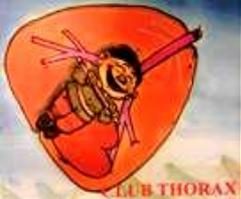

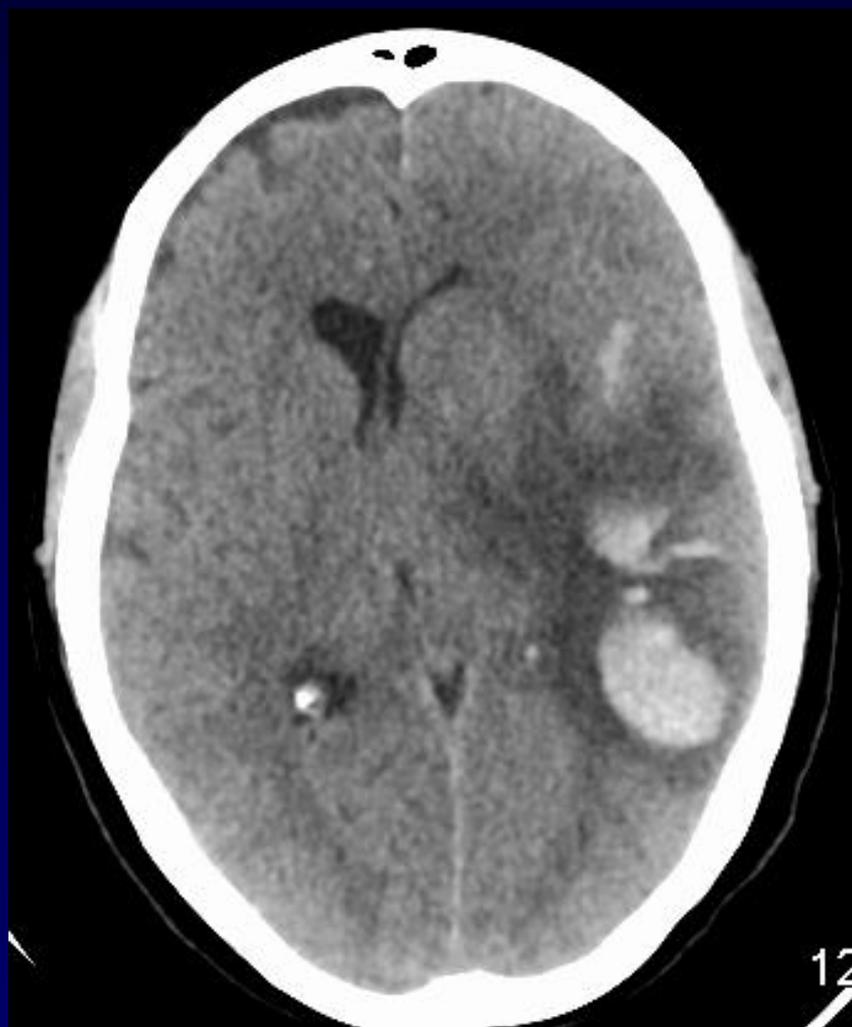

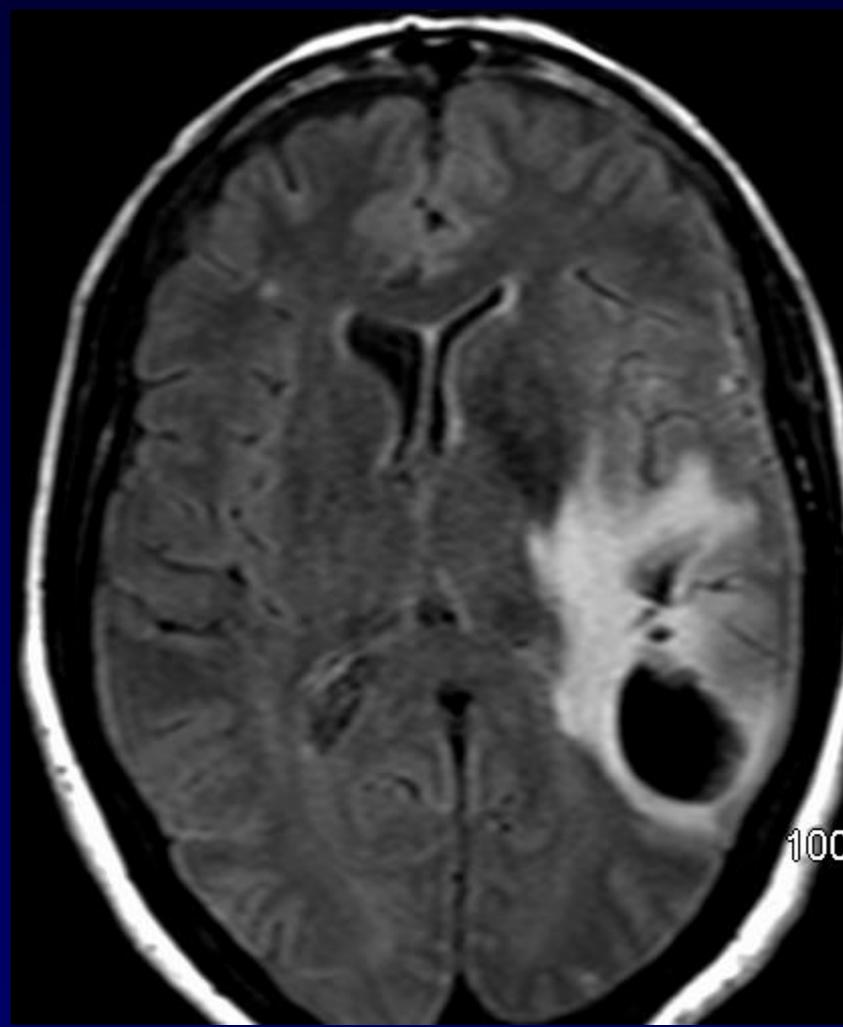

**ECHO CŒUR :**

**Recherche FOP :**

**négative ...**

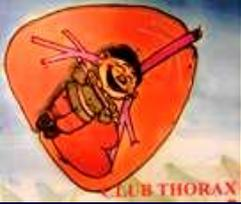

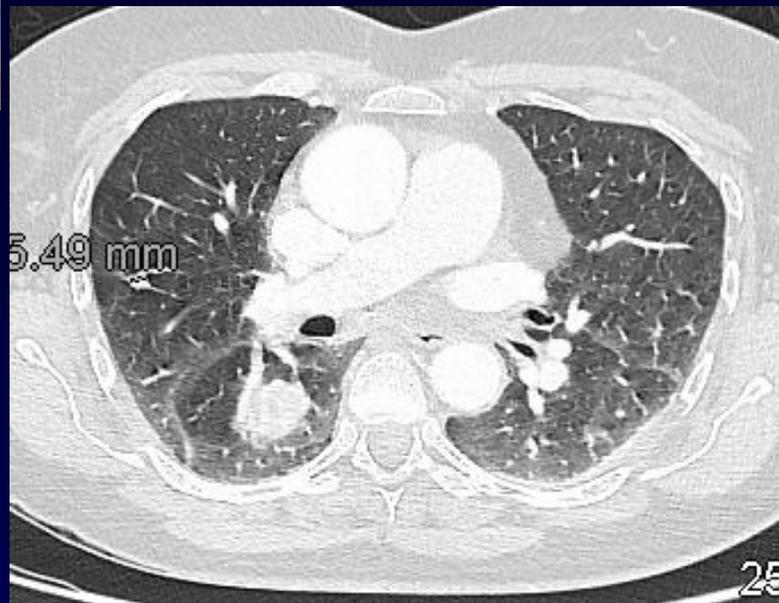

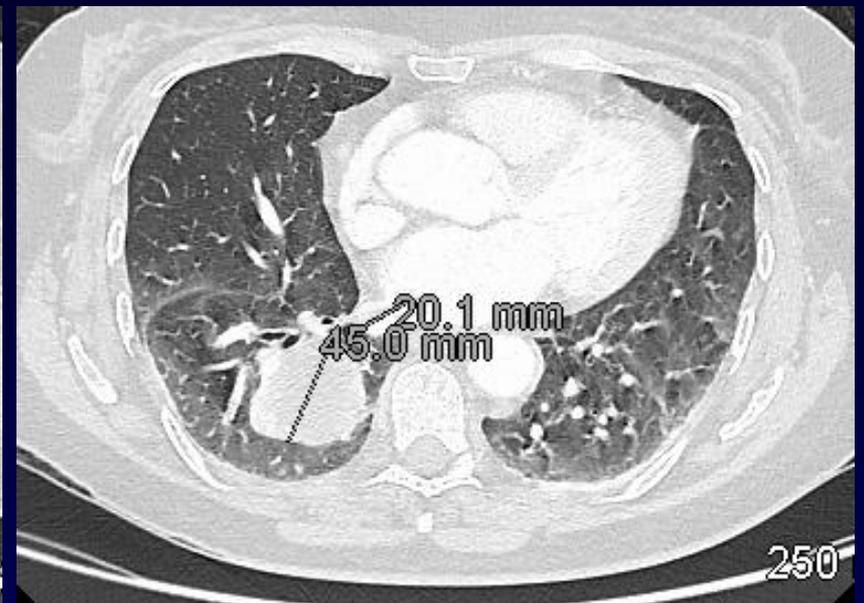

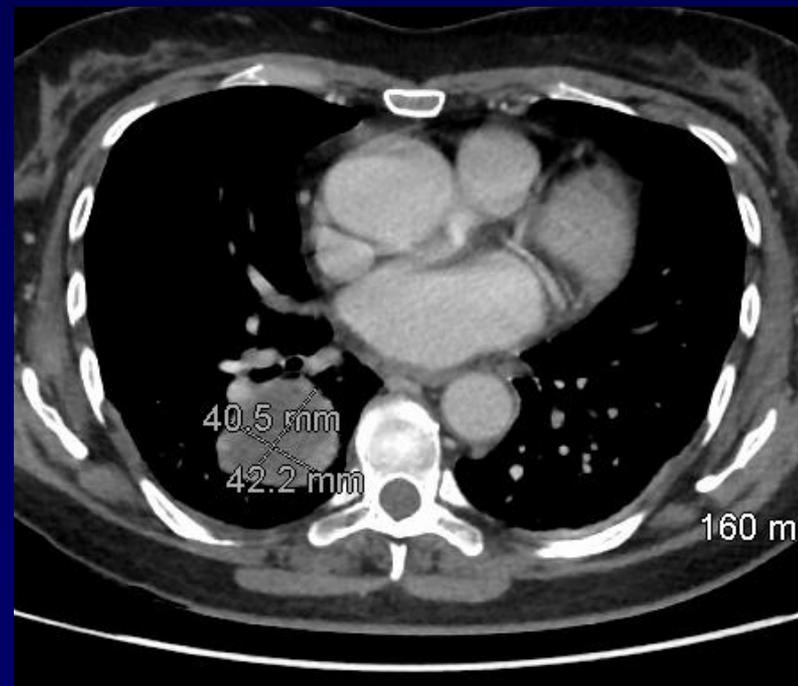

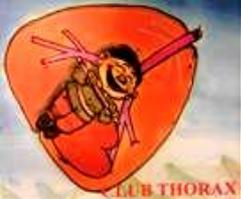

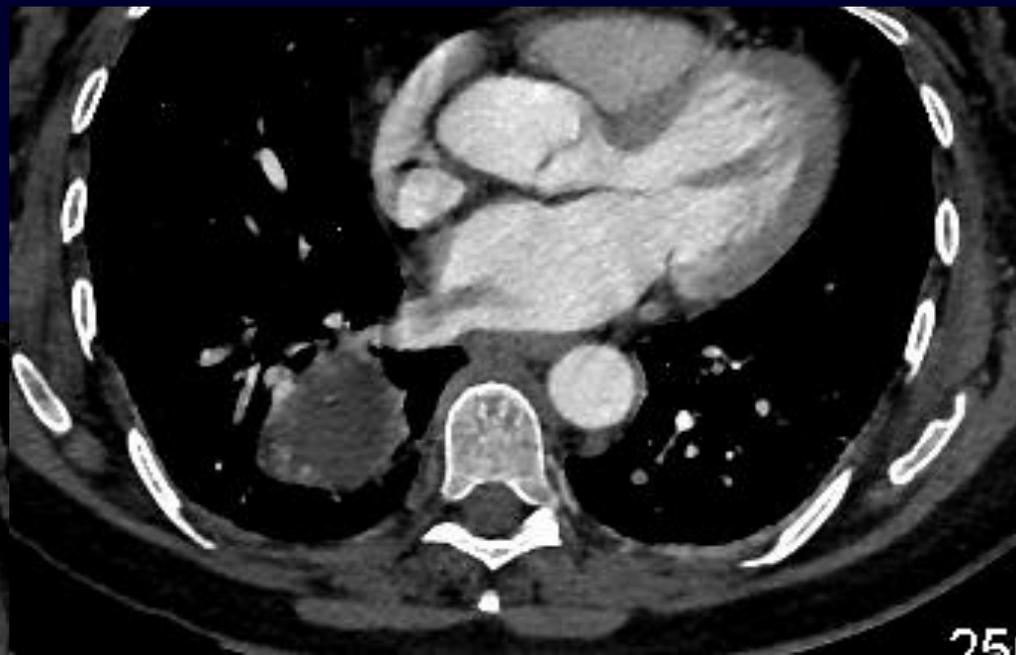

251



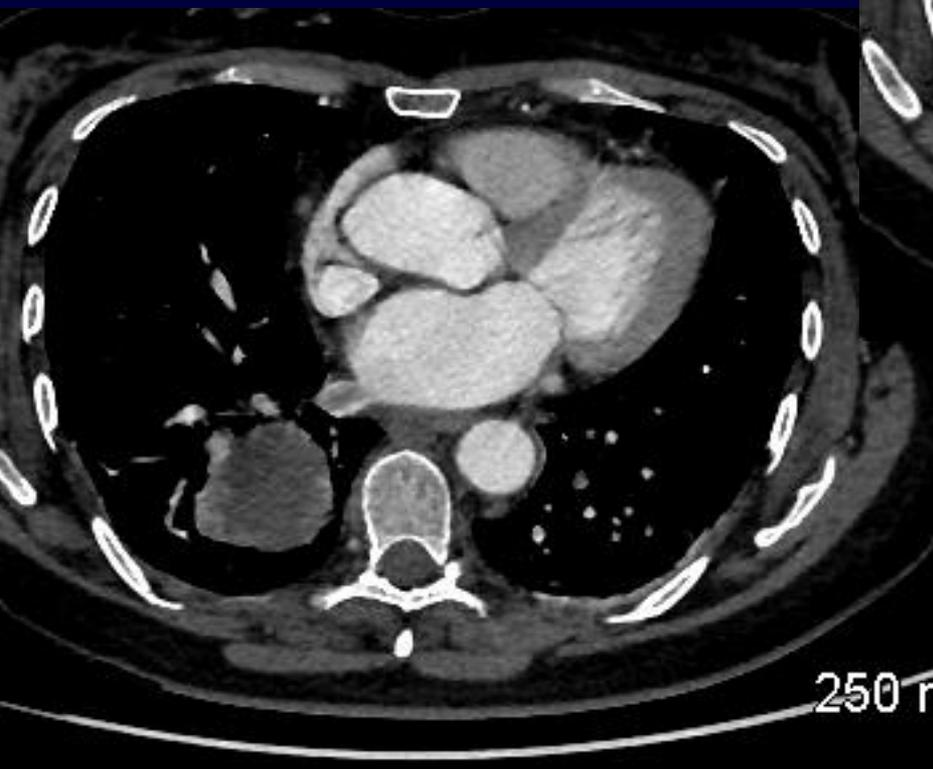

250 r





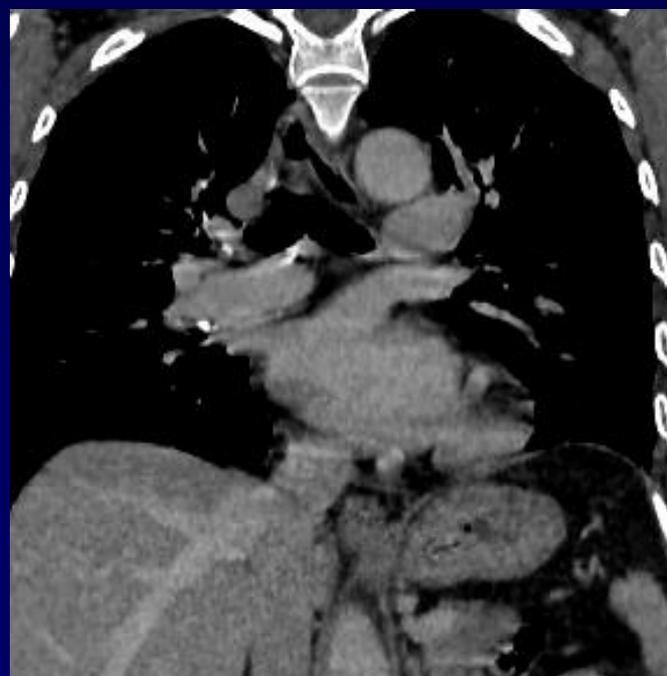

**DIAGNOSTIC ?**



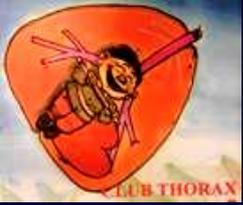

**Diagnostic :**

**Adeno K bronchique**

**envahissant VP et OG**

**Et donc ...métastases cérébrales multiples**

**(début de l'histoire clinique)**



**Nouvelle ECHO – CŒUR ...:**

**Confirme envahissement OG**



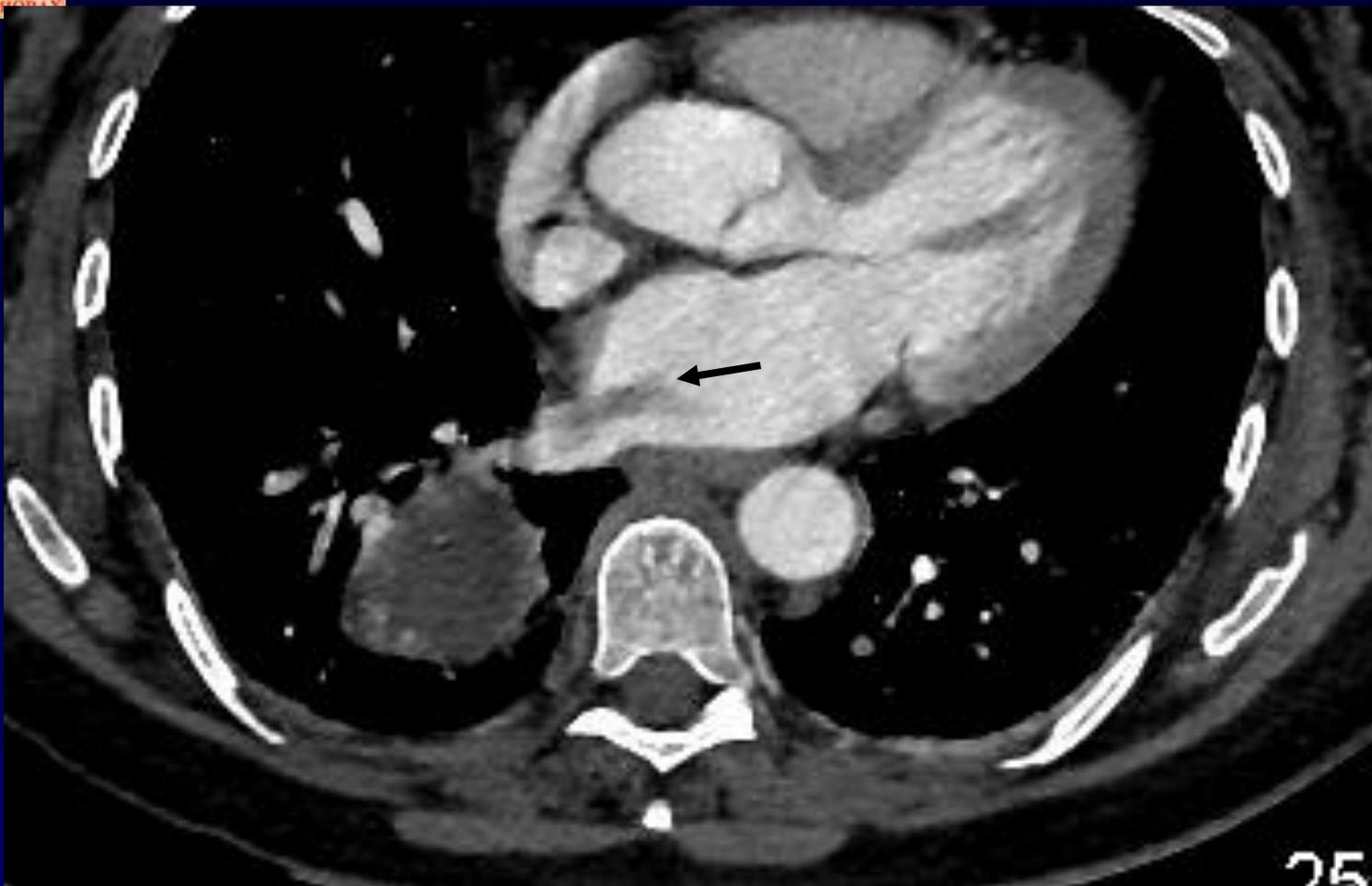

À différencier d'un **Flux** ...